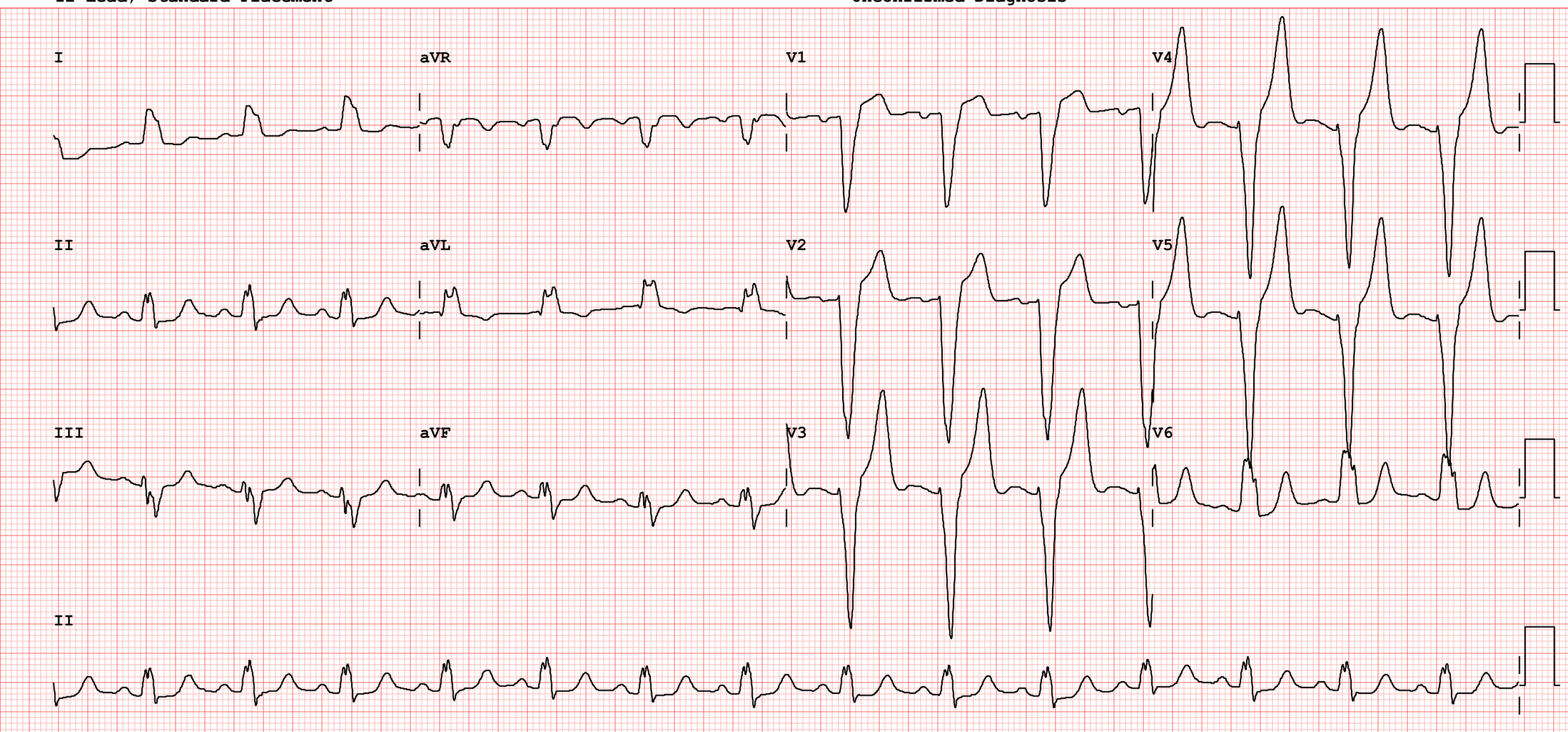
GOPU SHANKARAIAH 25/08/2022 19:06:09

58 Years Male SRINIVASA HEART CENTRE,HNK,WGL.

Rate	88	. SINUS RHYTHM.....normal P axis, V-rate 50- 99
RR	682	. PROBABLE LEFT ATRIAL ENLARGEMENT.....P >50mS, <-0.10mV V1
PR	161	. LEFT BUNDLE BRANCH BLOCK.....QRSd>120, broad/notched R
QRSD	170	. BASELINE WANDER IN LEAD(S) V1,V2,V3,V4,V6
QT	425	
QTcB	515	
QTcF	483	
--AXIS--		
P	65	
QRS	5	
T	90	

- ABNORMAL ECG -

12 Lead; Standard Placement Unconfirmed Diagnosis



Device: Speed: 25 mm/sec Limb: 10 mm/mV Chest: 10.0 mm/mV F 60~ 0.15-150 Hz 100B CL P?